

International Journal of Case Reports and Images



Cover Figure:



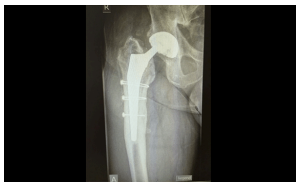

All Articles:



Contents

Vol. 7, No. 12 (December 2016)

Cover Image

Preoperative anteroposterior radiograph showing a clearly eccentric head of the femoral prosthesis within the acetabular component. The polyethylene liner cannot be seen.

Case Series

- 776** Clinical applications of minimally invasive periodontal plastic surgery
Sangeeta Singh, Saravanan SP, Devendra Srivastava, Raghvendra MH, A. K. Shreehari
- 781** Diverticular disease of colon: Changing trends
Ajithakumari K., Philip Umman, Roshan Varkey, Deepak Johnson, Geetha Gopal, Abraham John

Case Reports

- 787** Coexistence of porokeratosis of Mibelli with nail dystrophy to disseminated superficial porokeratosis
Ouédraogo Nomtongo Amina, Ouédraogo Sidoma Muriel, Tapsoba Gilbert Patrice, Andonaba Jean Baptiste, Niamba Pascal, Traoré Adama
- 791** Scrotal fecal fistula due to enteric perforation in inguinal hernia
Bhavinder Arora
- 795** Eosinophilic enteritis: A case report
Ilavarasi Lakshmanan, Ratnakar Kini, Pugazhendhi Thangavelu, Mohammed Ali
- 800** Littoral cell angioma in a patient with Ehlers–Danlos syndrome on biologic immunosuppression for psoriatic arthritis
Daniel Gorman, Reece Bergstrom
- 805** Hand, foot, and mouth disease: An emerging disease in immunocompetent adults
Abraham T. Yacoub, Sowmya Nanjappa, Ganesh Gajanan, Chandrashekar Bohra, John N. Greene
- 810** Extensive reversible periependymal ventricular enhancement on magnetic resonance imaging scan in a patient with neuromyelitis optica
Anza B. Memon, Kumar Rajamani, Robert P. Lisak
- 815** Sexual dysfunction as the initial clinical feature of a massive intrasphenoidal meningoencephalocele: A case report
Chi-Man Yip, Jui-Hsun Fu, Shu-Shong Hsu
- 819** Liver abscess secondary to the migration of a wooden skewer swallowed unintentionally: A case report
Emel Ozveri, Eser Vardareli, Ozdal Ersoy, Metin Ertem, Nurdan Tozun

- 823** Amoebic liver abscess revealing a situs inversus totalis
Papa Abdoulaye Bâ, Papa Amath Diagne, Thomas Marcel Mbar Wade, Babacar Mbengue, Balla Diop, Sekou Amadou Soumah
- 827** Delayed acute abdomen of a farthest wandering fecalith retained after laparoscopic appendectomy
Ahmet Kocakusak, Mehmet Kulus, Yusuf Emre Altundal
- 832** Late polyethylene liner dissociation after cement-free hip joint replacement: A case report
Ghassan Almaimani, Christoph Schreyer
- 836** *Exophiala pneumonia* presenting as an eosinophilic pneumonia in an immunocompetent patient
Jonathan K. Callaway, Adriane I. Budavari, Kashif Yaqub, Roberto L. Patron, Karen L. Swanson
- 841** Trocar site hernia: A rare incidental case
Kemal Arda, Kansav Tunc Kizilkanat, Hasan Aydin, Halil Ibrahim Serin
- 844** Metastasis in neck of clear cell renal carcinoma: A case report
Andrés C. Limardo, Emilio Soza, Adrian Ortega, Rubén Padín
- 848** An atypical presentation of Lemierre's syndrome with eye and facial pain: A case report with *Streptococcus intermedius*
Jordana Cheta
- 853** Autoimmune thyroiditis and thyroid cancer in a child with lymphocytic infundibuloneurohypophysitis
Mirjana Kocova, Daniela Pop Gjorcheva, Elena Kochova

Case in Images

- 858** Multiple cutaneous metastases from squamous cell carcinoma base of tongue: A very rare case report
Neeru Bedi, Pardeep Garg, Yashna Gupta

Clinical Images

- 864** Three-dimensional representation of teeth with root dilaceration
Toshiko Inoue, Makoto Saito, Fumio Nishimura, Takashi Miyazaki

SUBMISSION INSTRUCTIONS

All manuscripts, including illustrations, should be submitted at: www.ijcasereportsandimages.com/submit or email to: submit@ijcasereportsandimages.com

Author Guidelines: www.ijcasereportsandimages.com/submit/instructions-for-authors.php

For any questions contact the Editorial Office via e-mail at: info@ijcasereportsandimages.com or Fax: 1-773-409-5040