International Journal of
Case Reports and Images

Cover Figure:

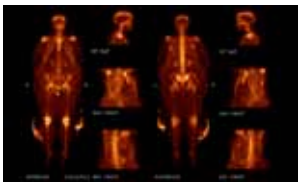

All Articles:

Open Access

Contents

Vol. 7, No. 9 (September 2016)

Cover Image

Bone Scan: No randomly distributed foci of increased activity to suggest metastatic disease. Symmetric, diffuse activity in the skull is noted, due to hyperostosis. The axial and appendicular skeleton demonstrate diffuse increased uptake with no focal lesions. Diffuse, symmetric, relatively extensive soft tissue uptake is also noted, corresponding to the anasarca. Physiologic renal activity is seen and noted to drain into the bilateral nephrostomy tubes.

Case Series

563 Dengue and typhoid co-infection: A case report from a tertiary care hospital in South India
Vigna Seshan R.V., Gopalsamy S., Padma Srikanth

Case Report

566 Adult idiopathic ileocolic intussusception: A case report
Masaki Bannai, Antonio Pais

570 Crohn's disease successfully treated with the paleolithic ketogenic diet
Csaba Tóth, Andrea Dabóczi, Mark Howard, Nicholas J. Miller, Zsófia Clemens

579 Implantable cardioverter defibrillator pocket infection caused by *Stenotrophomonas maltophilia*
Michael Buege, Amanda Bushman, Leyla Best, Geoffrey C. Wall

583 Tubo-ovarian abscesses with elevated CA-125: A case report
Kwok Wan Yeung, Hsin Chih Chao

587 Acute generalized exanthematous pustulosis in the ambulatory care setting
LT Mark C. Hubbard, LT John C. Walsh, LCDR Megan A. Brelsford

592 Obstructed direct inguinal hernia: A rare encounter
Sudhir Kumar Mohanty, Kumarmani Jena, Tanmaya Mahapatra, Jyoti Ranjan Dash, Ajax John, Dibyasingh Meher

596 The 33 months progression of an atrial myxoma
Karel T.S. Valenta, Sabrina S. Sam, Ethan A. Burns, Nan Ni

599 Dyskeratosis congenita with leukoplakia: The differential diagnosis to consider and multidisciplinary management
Lauren Magnani, Danilo C. Delcampo, Marian Russo

603 Port site hydatid cyst in operated case of laparoscopic cystostomy for liver hydatid cyst: A rare complication of laparoscopic hydatid cystostomy
Chirag K. Patel, Samir M. Shah, Smit M. Mehta, Vikram B. Gohil

606 An unusual case of Erdheim–Chester disease
Guillermo Andres Cortes, Sara C. Acree, Helga Van Herle

Clinical Images

612 Posterior reversible encephalopathy syndrome
Abdullah Siddiqui, Yasir Ahmed

615 Pneumopericardium resulting in pneumoperitoneum in a newborn with congenital diaphragmatic hernia
Thomas Pennaforte, Antoine Payot

618 Scrub typhus cases in a family
Yasuyuki Taooka, Gen Takezawa

Letter to the Editor

622 Small bowel occlusion due to Anisakis infection
Maddalena Zippi, Daniela De Nitto, Giuseppe Grassi, Ingrid Febbraro

SUBMISSION INSTRUCTIONS
All manuscripts, including illustrations, should be submitted at: www.ijcasereportsandimages.com/submit or email to: submit@ijcasereportsandimages.com
Author Guidelines: www.ijcasereportsandimages.com/submit/instructions-for-authors.php
For any questions contact the Editorial Office via e-mail at: info@ijcasereportsandimages.com or Fax: 1-773-409-5040