

International Journal of Case Reports and Images



Cover Figure:



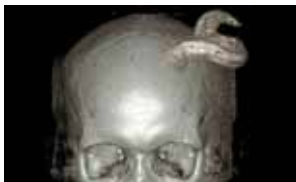

Contents

Vol. 7, No. 5 (May 2016)

Cover Image

Cutaneous horn on computed tomography scan (3-D reconstruction)

Case Series

- 287** Migration of endoluminal gastroesophageal stents: A case series
Kent C. Sasse, David L. Warner, Jared Brandt, Ellen Ackerman
- 292** Coronary pulmonary fistula: A case series
Maarten Van Caenegem, Hans Vandekerckhove

Case Report

- 296** An unusual presentation of papillary thyroid carcinoma in the lateral aspect of the neck
Ghassan Almaimani, Frank Forst, Thomas Zoedler, Bayan Almaimani
- 300** A case of Stevens–Johnson syndrome in a patient on ipilimumab
Mohini Pathria, Jyoti Mundi, Joshua Trufant
- 303** Small bowel obstruction in an adult patient with situs ambiguous and mid gut malrotation
Shwe Phyho Han, Jonathan Grassby
- 306** Idiopathic orofacial granulomatosis: A case report
Dhupar Anita, Carvalho Karla M., Spadigam Anita, Syed Shaheen
- 311** Dorsal penile frenulum: A rare developmental abnormality
Bhavinder Arora
- 314** Phlegmasia cerulea dolens complicated by methylenetetrahydrofolate reductase genetic mutation
Jason A. Fried, Lauren M. Wright

- 323** Micro invasive papillary thyroid lesion in a post living donor liver transplant patient: A case report
Khaled Abdel Wahab, Essam Attia, Mohammad Arafa, Mohamed El Sorogy, Mohamed Abdel Wahab
- 327** Gallbladder torsion: A case study
Yasser Arafat, Marianna Zukiwskyj, Tarana Lucky, Mojgan Rahimi, Polbert Diaz, Suntharalingam Shivananthan
- 332** A case report on cervico-medullary epidermoid tumor presenting with hydrocephalus
Sunil Munakorni, Binod Bhattarai, Iype Cherian
- 336** Pseudoxanthoma elasticum: A case report
Ayman Elgendy, Abdalaziz Altaweel, Eslam Alshawadfy, Eman Ali, Magdy Afify, Morad Abouelela, Kareem Khalil, Ahmed M. Elsaidi
- 341** Large cutaneous horn in a young African-American female
Jeremy Bosworth, Ashley Modica, Ikenna Nweze, George Angus
- 346** Respiratory epithelial adenomatoid hamartoma of the maxillary sinus: A case report
Gerry Raymond Joviolo, Kartono Sudarman, Agus Surono
- 350** Sebaceous cell carcinoma of axilla: A rare case report
Aftab Shaikh, Rajesh Chincholkar, Samarth Agarwal, Aman Singh, Arshad Khan, Dhiraj Patil

All Articles:



- 318** A parathyroid cyst associated with an adenoma causing primary hyperparathyroidism (PHPT): Gamma camera localization for case with MIBI scan-negative PHPT
Takaaki Fujii, Reina Yajima, Hironori Tatsuki, Hiroyuki Kuwano

SUBMISSION INSTRUCTIONS

All manuscripts, including illustrations, should be submitted at: www.ijcasereportsandimages.com/submit or email to: submit@ijcasereportsandimages.com

Author Guidelines: www.ijcasereportsandimages.com/submit/instructions-for-authors.php

For any questions contact the Editorial Office via e-mail at: info@ijcasereportsandimages.com or Fax: 1-773-409-5040