

International Journal of Case Reports and Images



Cover Figure:



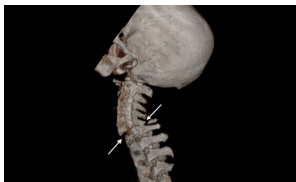

All Articles:



Contents

Vol. 7, No. 2 (February 2016)

Cover Image

Computed tomography scan showed a fracture in C6-C7 vertebral corpus, posterior subluxation of C7 corpus and line in spinous process C6.

Case Series

- 75 Takayasu's arteritis: Rare but not infrequent...
Tasnim Ahsan, Uzma Erum, Rukhshanda Jabeen, Danish Khowaja, UroojLal Rehman
- 81 Pain in heels: Two cases with piezogenic pedal papules
Emrullah Hayta, Sibel Berksoy Hayta, Melih Akyol, Ozlem Sahin, Sedat Ozelik
- 85 Parastomal hernia repair with urinary bladder matrix grafts: A case series
Kent C. Sasse, David L. Warner, Ellen Ackerman, Jared Brandt
- 92 Premedication protocol for iron infusions in patients with anaphylactic reaction to parenteral iron: A case series
Katheryn D. Hudon, Lemuel Sibulo, Albert M. Brady

Case Report

- 97 Video-assisted lung lobectomy in cardiac transplant recipient: Dynamic monitoring of cardiac output and fluid responsiveness
Marco Rispoli, Giuseppe Rossi, Moana Nespoli, Dario Mattiacci, Marianna Esposito, Antonio Corcione, Salvatore Buono
- 102 A case of progressive tetraparesis due to cervical epidural abscess
Sunil Munakomi, Binod Bhattarai
- 106 A rare presentation of tuberous sclerosis complex; Complicated renal cyst leads to sepsis
Ourania S. Kotsiou, Konstantinos I. Gourgoulianis
- 111 Tetraplegia developing with skull traction in patients with ankylosing spondylitis (AS): A case report
Emrullah Hayta, Ahmet Karadağ, Cesur Gumus

- 115 An acute presentation of paragonimiasis within masseteric muscle in emergency department
Asaad S. Shujaa
- 118 An unusual case of reactivation of herpes zoster after Guillain-Barré syndrome in an immunocompetent child
Lahmouad Asma, Mouaffak Youssef, Younous Said
- 123 Unmasking IgG4-related autoimmune pancreatitis from pancreatic cancer: A lesson learned
Ashwad Afzal, Seema Chittalae, Ivan Wong, Petros Efthimiou
- 127 A rare case of anhidrotic ectodermal dysplasia in a six-year-old boy
Bismah Gul, U. Narayan Reddy, Swathi Chacham, S. Ali khurram, Naila Mazher, Taha Mustafa, E. Apoorva

Clinical Images

- 132 Massive subcutaneous emphysema after domestic fall
Ida Carine Bø, Erik Waage Nielsen
- 135 Rituximab-related posterior reversible encephalopathy syndrome in HUS patient post kidney transplant
Mohamad Habli, Nada Elyoussef, Mounir Khoury, Najat Joubran Fares

Letter to Editors

- 140 Ureteroscopy-assisted retrograde nephrostomy (UARN) for staghorn calculi in the horseshoe kidney
Mari Ohtaka, Takashi Kawahara, Hiroki Ito, Hideyuki Terao, Shinnosuke Kuroda, Kengo Yasuda, Hiroji Uemura, Masahiro Yao, Junichi Matsuzaki

SUBMISSION INSTRUCTIONS

All manuscripts, including illustrations, should be submitted at: www.ijcasereportsandimages.com/submit or email to: submit@ijcasereportsandimages.com

Author Guidelines: www.ijcasereportsandimages.com/submit/instructions-for-authors.php

For any questions contact the Editorial Office via e-mail at: info@ijcasereportsandimages.com or Fax: 1-773-409-5040