

# International Journal of Case Reports and Images



## Cover Figure:



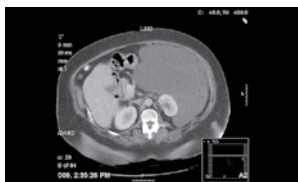

## All Articles:



## Contents

Vol. 5, No. 2 (February 2014)

### Cover Image

Figure 1: (B) Computed tomography (CT) scan Showing a large retroperitoneal mass adherent to the left kidney.

### Case Series

- 95 Frequent use of stun gun may be associated with vibration-induced Raynaud's phenomenon: A case series  
*Hafez Ghaheri, Mehrdad Karimi, Shervin Assari*

### Case Report

- 99 Primary systemic amyloidosis presenting at an early age: A case report  
*Arghya Chattopadhyay, Shatarupa Dutta, Amitava Majumder, Jayanta Das*
- 104 Maternal death as a complication of uterine perforation with associated bowel prolapse per vaginum following attempted termination of pregnancy at a peripheral hospital: A case report  
*Labaran D Aliyu, Makama B Salihu*
- 108 Retroperitoneal liposarcoma: A case report  
*M Sandra Jacob, Shirali Patel, Harvey Sasken, Yomayra Perez, Valerie Katz, Mark Ingram*
- 113 Perforation of Meckel's diverticulum caused by a fish bone: A case report  
*Hideki Shibata, Koichi Sato, Takashi Tada, Hiroshi Maekawa, Mutsumi Sakurada, Hajime Orita, Tomoaki Ito*
- 118 Bilateral synchronous breast cancer in an elderly man: A case report  
*Unmesh Vidyadhar Takalkar, Shilpa Balaji Asegaonkar, Balaji Narayan Asegaonkar, Pushpa Ravindra Kodlikeri*
- 122 Isolated ileal heterotopic pancreas in a child: A clinically undetected cause of ileoileal intussusception  
*Sarika Verma, Pankaj Bansal, Vivek Manchanda, Ruchika Gupta*
- 126 Disseminated *Rhodococcus rhodochrous* infection in an immunocompromised patient  
*Setu Patolia, Eneh Kennedy, Zahir Mehjabin, Neerja Gulati, Swati Patlia, Dharani Narendra, Rakesh Vadde, Saurav Pokharel, Frances Schmidt, Joseph Quist, Danilo Enriquez*

- 131 Refractory bilateral scrotal ulcers with numerous IgG4-positive plasma cells: Another skin location for IgG4-related sclerosing disease  
*Jaclyn L Jerz, Jae Y Ro, Alberto G Ayala*
- 135 Non-traumatic vertebral fractures: An uncommon complication following the first episode of a convulsive seizure  
*Nalli Ramanathan Uvaraj, Nalli Ramanathan Gopinath, Aju Bosco*
- 140 Miliary tuberculosis in an immunocompetent male  
*Chidozie Charles Agu, Patolia Setu, Hiba Basheer*
- 145 DRESS syndrome associated with allopurinol  
*Chidozie Charles Agu, Hiba Basheer*
- 150 Wilkie's syndrome: A rare cause of vomiting and weight loss  
*Ali Coşkun, Deniz Uçar, Erdem Barış Carti, Erkan Oymaci, Mehmet Yıldırım, Nazif Erkan*
- 155 Bipartite patella separation with quadriceps tendon avulsion: A rare surgical case  
*Hasan Raza Mohammad, S Bitar, I Mc Laughlin-Symon, A Henry, G Batra*
- 160 Malignant triton tumor of maxilla: A case report  
*Rajiyoti Das, Anupam Sarma, Partha Sarathi Chakraborty, Jagannath Dev Sharma, Amal Chandra Katak*
- 165 Ascaris intestinal perforation after trivial trauma  
*Kuldip Singh Ahi, Anand Munghate, Mahak Chauhan, Harnam Singh, Ashwani Kumar*
- 169 Bleeding from aberrantly originating left gastric artery diagnosed by computed tomography scan  
*Mahibul Islam, Sonia Sandip, Md. Abu Masud Ansari, Raj Kapur*
- 174 Rapid regrowth of a large hepatic cyst following spontaneous rupture  
*Tomoki Nakajima, Manabu Okajima, Akiko Shibuya, Junko Yamaoka, Toshiaki Nakashima, Yoshito Itoh*

## SUBMISSION INSTRUCTIONS

All manuscripts, including illustrations, should be submitted at: [www.ijcasereportsandimages.com/submit](http://www.ijcasereportsandimages.com/submit) or email to: [submit@ijcasereportsandimages.com](mailto:submit@ijcasereportsandimages.com)

Author Guidelines: [www.ijcasereportsandimages.com/submit/instructions-for-authors.php](http://www.ijcasereportsandimages.com/submit/instructions-for-authors.php)

For any questions contact the Editorial Office via e-mail at: [info@ijcasereportsandimages.com](mailto:info@ijcasereportsandimages.com) or Fax: 1-773-409-5040

# International Journal of Case Reports and Images



## Cover Figure:



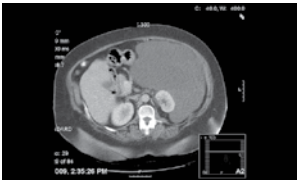

## Contents

Vol. 5, No. 2 (February 2014)

### Clinical Images

---

- 180** Metastatic melanoma causing multiple small bowel intussusceptions  
*Mark Halls, James Williamson, Mike Williamson*
- 183** Moyamoya by magnetic resonance imaging scan  
*Caroline Edward Ayad, Ahmed Alamin Alnoor, Aymen El-Mesallamy*
- 186** Differentiation of pulmonary artery sarcoma from pulmonary embolus utilizing 128-slice dual source prospective cardiac-gated computed tomography scan  
*Antonino Germana, Nathan C Hawkes, Scott A Alexander, Gilbert E Boswell*

## All Articles:



## SUBMISSION INSTRUCTIONS

All manuscripts, including illustrations, should be submitted at: [www.ijcasereportsandimages.com/submit](http://www.ijcasereportsandimages.com/submit) or email to: [submit@ijcasereportsandimages.com](mailto:submit@ijcasereportsandimages.com)

Author Guidelines: [www.ijcasereportsandimages.com/submit/instructions-for-authors.php](http://www.ijcasereportsandimages.com/submit/instructions-for-authors.php)

For any questions contact the Editorial Office via e-mail at: [info@ijcasereportsandimages.com](mailto:info@ijcasereportsandimages.com) or Fax: 1-773-409-5040