

International Journal of Case Reports and Images



Cover Figure:



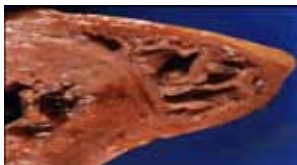

All Articles:



Contents

Vol. 4, No. 2 (February 2013)

Cover Image

Figure 3: Autopsy findings of right and left ventricular hypertrabeculations, and a mural thrombus.

Review Article

- 86** Camphor (*Cinnamomum camphora*), a traditional remedy with the history of treating several diseases
Rafie Hamidpour, Soheila Hamidpour, Mohsen Hamidpour, Mina Shahari

Case Series

- 90** Pleomorphic adenoma of hard palate: A report of four cases
Sheela Chaudhari, Deepa Hatwal, Ashok, Vijay Suri

Case Reports

- 95** Primary oral myiasis: A clinical presentation in cerebral palsy
Abdul Ahad G Khan, Kanchan Milind Shah
- 99** Acute presentation of deep vein thrombosis in Achilles tendon rupture: A case report
Rafik Yassa, Kiran Singh Kandola, A Sharma
- 103** Intestinal hydatidosis in unusual location: A case report
Nagarekha Kulkarni
- 108** Pulmonary alveolar microlithiasis
Anita Flynn, Anuradha D Agastyaraju
- 111** Delayed presentation of psoas abscess previously misdiagnosed as deep venous thrombosis: A potentially devastating error
Victor Kong, George Oosthuizen, Musa Mthethwa, Kriban Reddy, Damian Clarke

- 115** Psychosocial interventions in a case of fibrodysplasia ossificans progressiva: A case report
Manisha Jha, Ruchi Varma Shanker, Anand Kumar, Tej Bahadur Singh

- 120** Quetiapine associated dyslipidemia and hyperglycemia in a pediatric overweight patient
Elizabeth Carreño, Vivekananda Dasari, Aditya Badheka, Shanti Yogananda, Swati Dave-Sharma

- 123** Sliding hernia with appendix, cecum, ascending colon forming sliding component and transverse colon and greater omentum forming contents of the sac: A case report
Manash Ranjan Sahoo, T Anil Kumar

- 127** Adenocarcinoma at previous gastrojejunostomy site
Saroj Kant Sahoo, Manash Ranjan Sahoo, Ved Bhaskar

- 131** Unconventional etiology for heart failure and stroke: Non-compaction cardiomyopathy
Srikanth Seethala, Srinivasa V Jampana, Gur C Adhar, Venkataraman Krishnaswami, Thomas Generalovich

- 135** Fournier's gangrene in a pediatric patient after prolonged neglected diarrhea: A case report
Sujoy Neogi, Piare Lal Kariholu, Deepak Chatterjee, Brajesh Kumar Singh, Rajnish Kumar

SUBMISSION INSTRUCTIONS

All manuscripts, including illustrations, should be submitted at: www.ijcasereportsandimages.com/submit or email to: submit@ijcasereportsandimages.com

Author Guidelines: www.ijcasereportsandimages.com/submit/instructions-for-authors.php

For any questions contact the Editorial Office via e-mail at: info@ijcasereportsandimages.com or Fax: 1-773-409-5040