

International Journal of Case Reports and Images



Cover Figure:



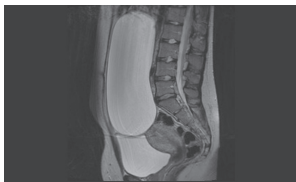

Contents

Vol. 7, No. 1 (January 2016)

Cover Image

MR pelvis with contrast: There is a large thin walled abdomino-pelvic cyst that has a craniocaudal extent of 22 cm and transverse measurements of 18.5 x 7 cm.

Case Series

- 1 Differential reversibility in heart failure due to hypothyroidism: A series of contrasting cases with review of literature
E. Samuel Roberto, Thein Aung, Ajay Agarwal, Roberto J. Colón

Case Report

- 7 Pediatric acute colonic pseudo-obstruction post complicated appendicitis
Yasir R. Alshareef
- 11 Exercise-induced coronary artery dissection in a 54-year-old male without atherosclerosis: A case report
Paul Ellis, Victoria Grey, Anthony D'Sa, Derek Connolly
- 15 A case report on the use of oral thiamine in a palliative care patient in the management of peripheral edema in a community setting in New South Wales, Australia
Vicki May Ling Tai
- 18 An interesting presentation of progressive multifocal leukoencephalopathy in apparently immunocompetent individual
Doungporn Ruthirago, Parunyou Julayanont, Jongyeol Kim
- 25 Case report of a 13-year-old boy with an obturator internus abscess and a need for re-imaging in this condition
Janka Fazekas, Bence Fazekas, Balazs Fazekas
- 30 An unusual cause of acute carpal tunnel syndrome: An undetected foreign body
Hakan Tekin, Ömer Faruk Koçak, Şafak Aktar
- 34 Neuroendocrine tumor of the breast: Is it primary or metastatic?
Ornela A. Dervishaj, Alexandra S. Renzi, Romulo Genato, Philip Q. Xiao, Armand P. Asarian

- 40 Poisoning from alcohol based hand sanitizer in a hospitalized patient
Madhavi Katikaneni, Hugo Villanueva
- 43 Fatal acute complete inferior vena cava thrombosis after inferior vena cava filter placement: Role of autopsy in elucidating the diagnosis
Amanda Liggett, Paul E. Marik
- 48 Intermammary pilonidal sinus: A rare presentation
Abdulwahid M. Salih, Fahmi H. Kakamad, Mustafa Hamamin Abdulqadr
- 51 Multiple primary cancers in a patient and CT scan features of inferior vena cava leiomyosarcoma: A case report
Muhammad Imran Butt, Muhammad Asif Shahzad
- 55 Atypical leiomyoma of the uterus: A case report
Sweta Singh, Monalisha Naik, Jagadish Chandra Behera, Pritinanda Mishra, Mamita Nayak
- 60 A case report of May-Thurner Syndrome associated with a large intra abdominal cyst
Fozia Saeed, Yazan S. Khaled, Venugopal K. Shankar

Case in Images

- 65 A diabetic woman with soft tissue complex pathology
Rodica-Elena Perciun, Ancuța Telcian

Clinical Images

- 72 Tuberculosis: When the key is the brain
Joana Cochicho, Emília Louro, Armando Carvalho

All Articles:



SUBMISSION INSTRUCTIONS

All manuscripts, including illustrations, should be submitted at: www.ijcasereportsandimages.com/submit or email to: submit@ijcasereportsandimages.com

Author Guidelines: www.ijcasereportsandimages.com/submit/instructions-for-authors.php

For any questions contact the Editorial Office via e-mail at: info@ijcasereportsandimages.com or Fax: 1-773-409-5040